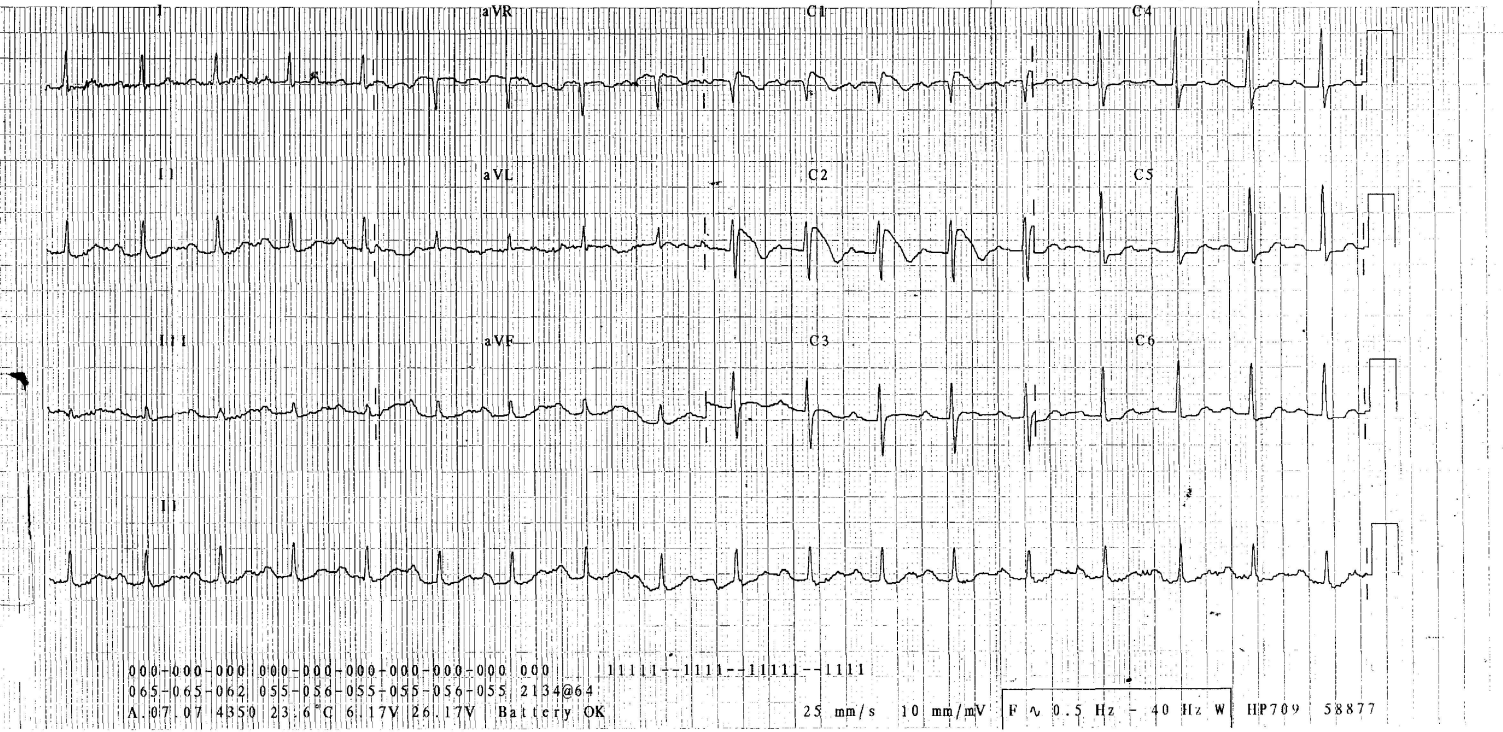
Rate	105	. AGE NOT ENTERED, ASSUMED TO BE 50 YEARS FOR PURPOSE OF ECG INTERPRETATION
PR	205	. SINUS TACHYCARDIA, RATE 105.....normal P axis, rate>=100
QRSD	88	. BORDERLINE AV CONDUCTION DELAY.....PR>195 age 16-60 rate 91-120
QT	307	
QTc	406	

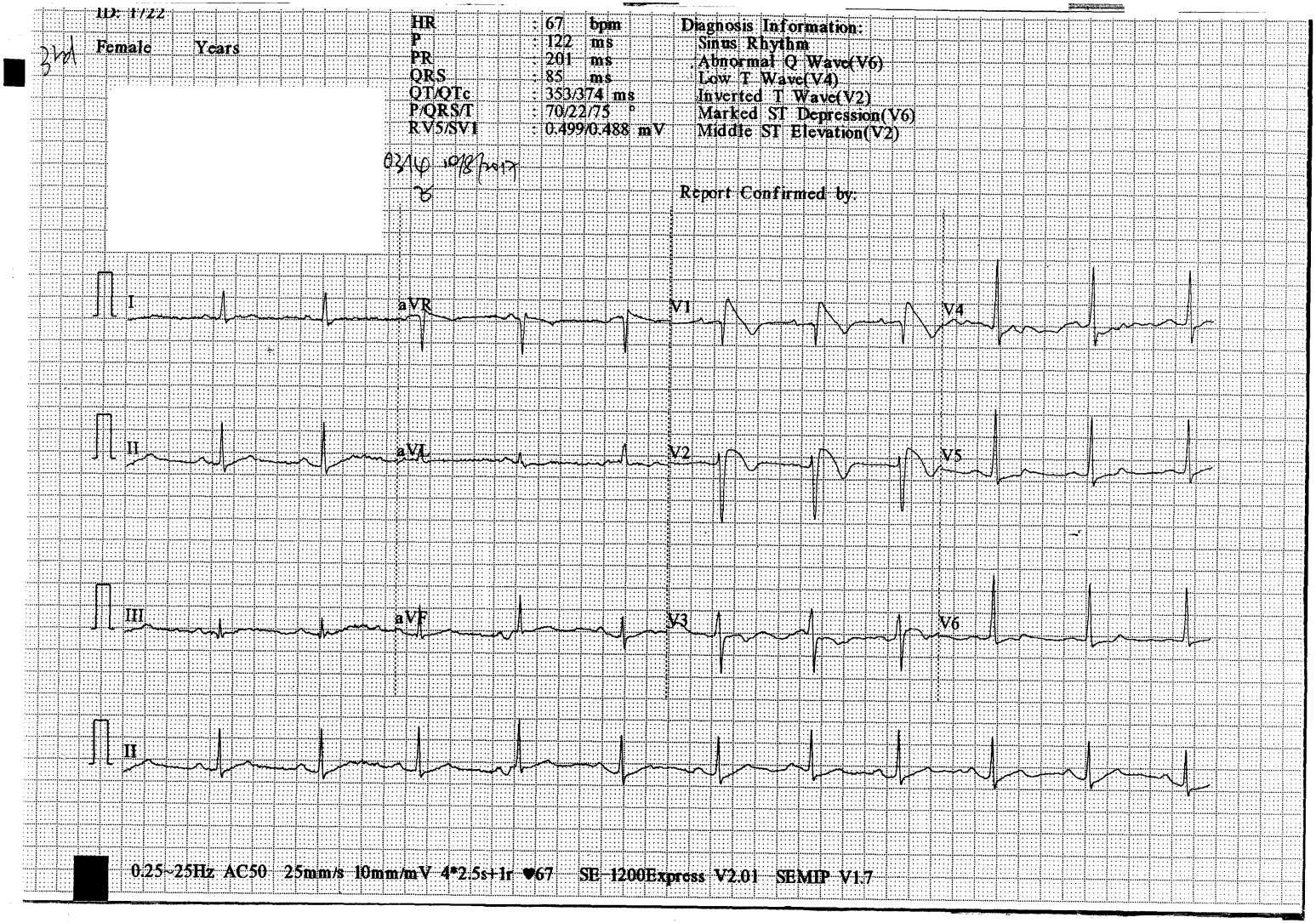
--Axis--

P	51
QRS	32
T	39

- BORDERLINE ECG -

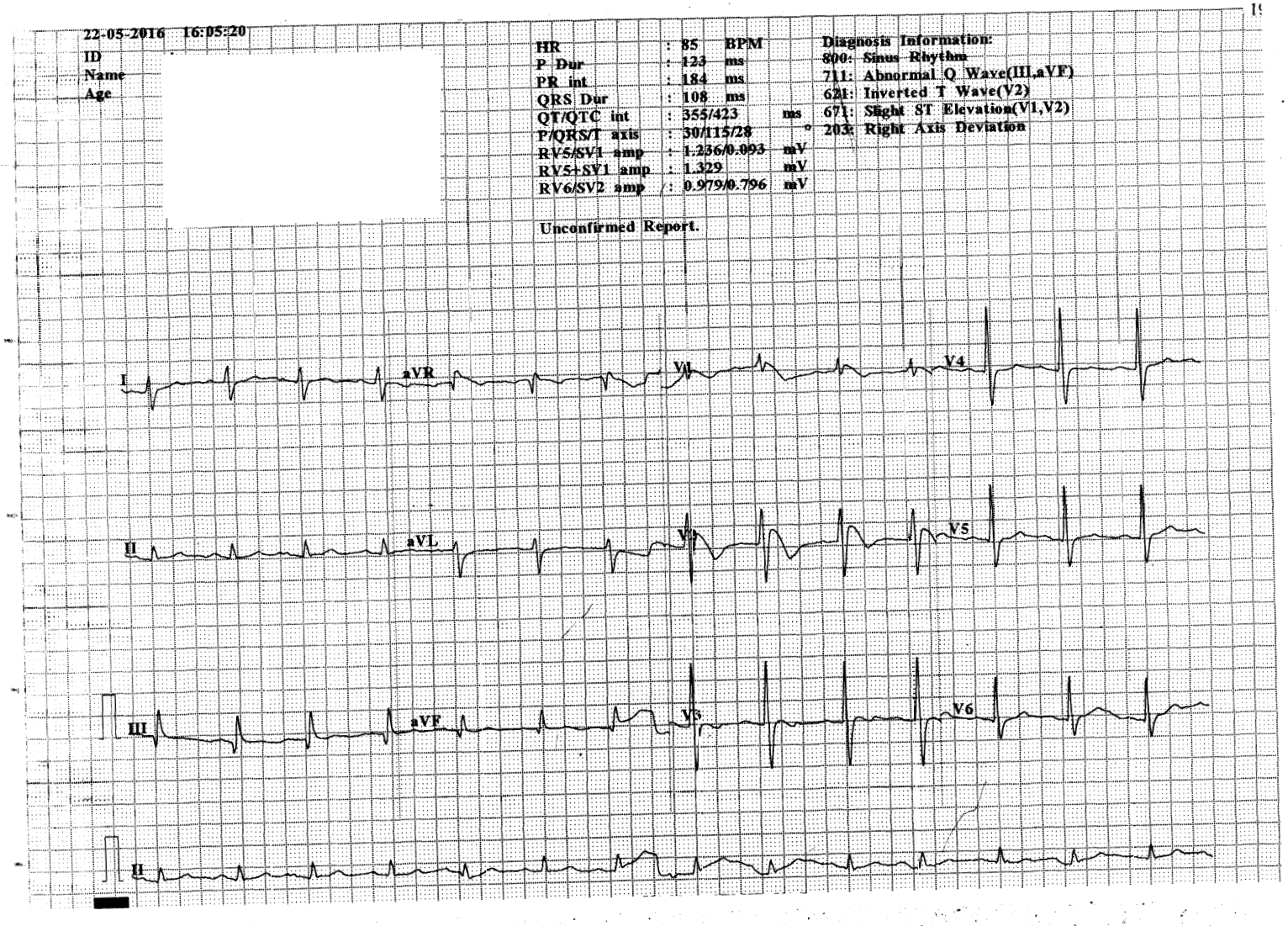
Unconfirmed diagnosis.




ID: 1722
Female Years
HR : 67 bpm
P : 122 ms
PR : 201 ms
QRS : 85 ms
QT/QTc : 353/374 ms
P/QRS/T : 70/22/75
RV5/SV1 : 0.499/0.488 mV
Diagnosis Information:
Sinus Rhythm
Abnormal Q Wave(V6)
Low T Wave(V4)
Inverted T Wave(V2)
Marked ST Depression(V6)
Middle ST Elevation(V2)
Report Confirmed by:
I
aVR
V1
V4
II
aVL
V2
V5
III
aVF
V3
V6
II
0.25~25Hz AC50 25mm/s 10mm/mV 4*2.5s+1r ♥67 SE-1200Express V2.01 SEMIP V1.7

(A&F

35003


22-05-2016 16:05:20
ID
Name
Age
HR : 85 BPM
P Dur : 123 ms
PR int : 184 ms
QRS Dur : 108 ms
QT/QTC int : 355/423 ms
P/QRS/T axis : 30/115/28 °
RV5/SV1 amp : 1.236/0.093 mV
RV5+SV1 amp : 1.329 mV
RV6/SV2 amp : 0.979/0.796 mV
Unconfirmed Report.
Diagnosis Information:
800: Sinus Rhythm
711: Abnormal Q Wave(III,aVF)
621: Inverted T Wave(V2)
671: Slight ST Elevation(V1,V2)
203: Right Axis Deviation
I
aVR
V1
V4
II
aVL
V2
V5
III
aVF
V3
V6
II

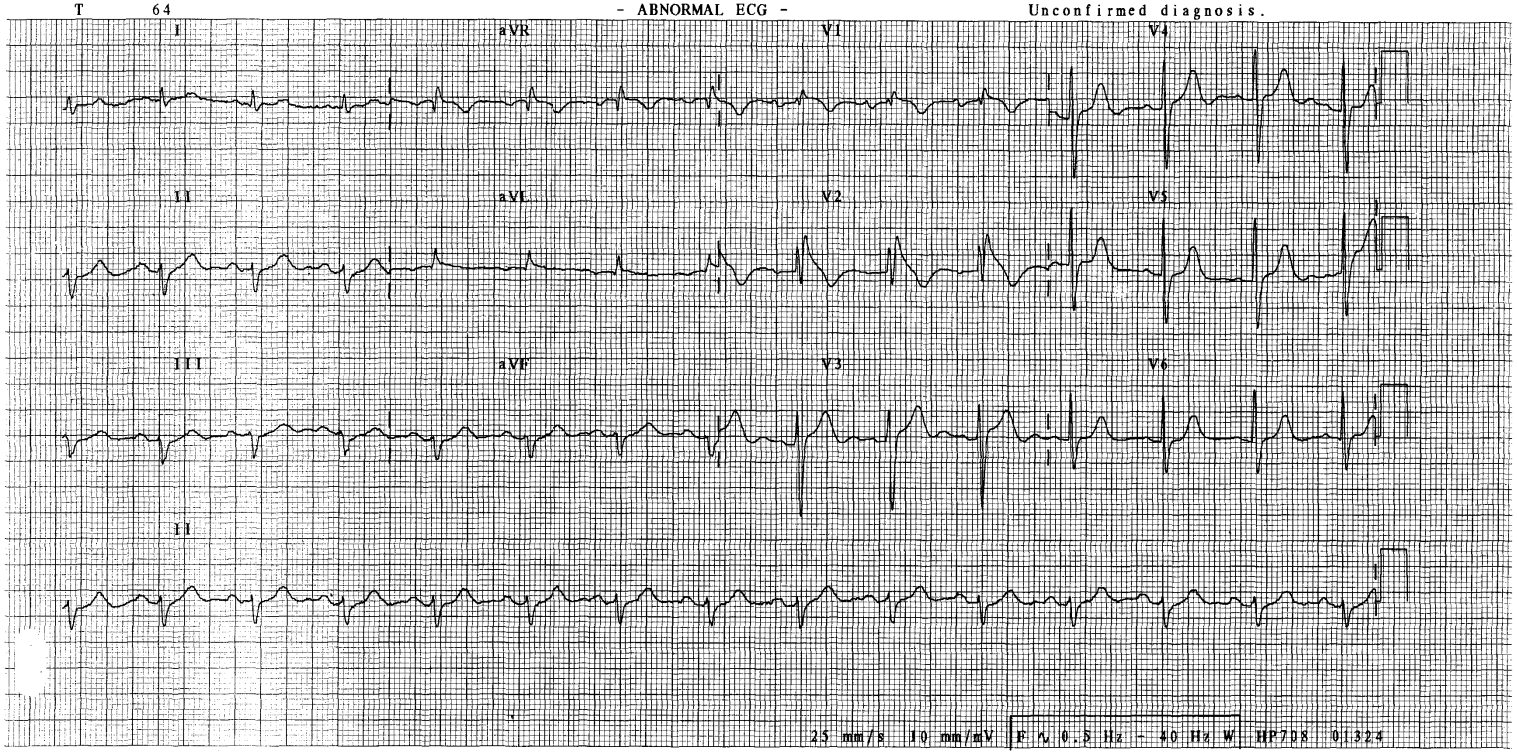
28-Feb-2010 16:15:29

Rate	85	. Normal sinus rhythm, rate 85	Normal P axis, PR, rate & rhythm
PR	186	. Left anterior fascicular block	QRS axis -45 deg., I:40 inferior
QRSD	93	. Early transition with RSR' in V1 or V2	QRS positive and R' in V1 or V2
QT	367	. Left atrial enlargement	P' -.10 mV and 40 mS in V1
QTc	436	. Anterolateral ST elevation	ST > .15 mV I,aVL,V2-V6

--Axis--
P 71
QRS -85
T 64

- ABNORMAL ECG -

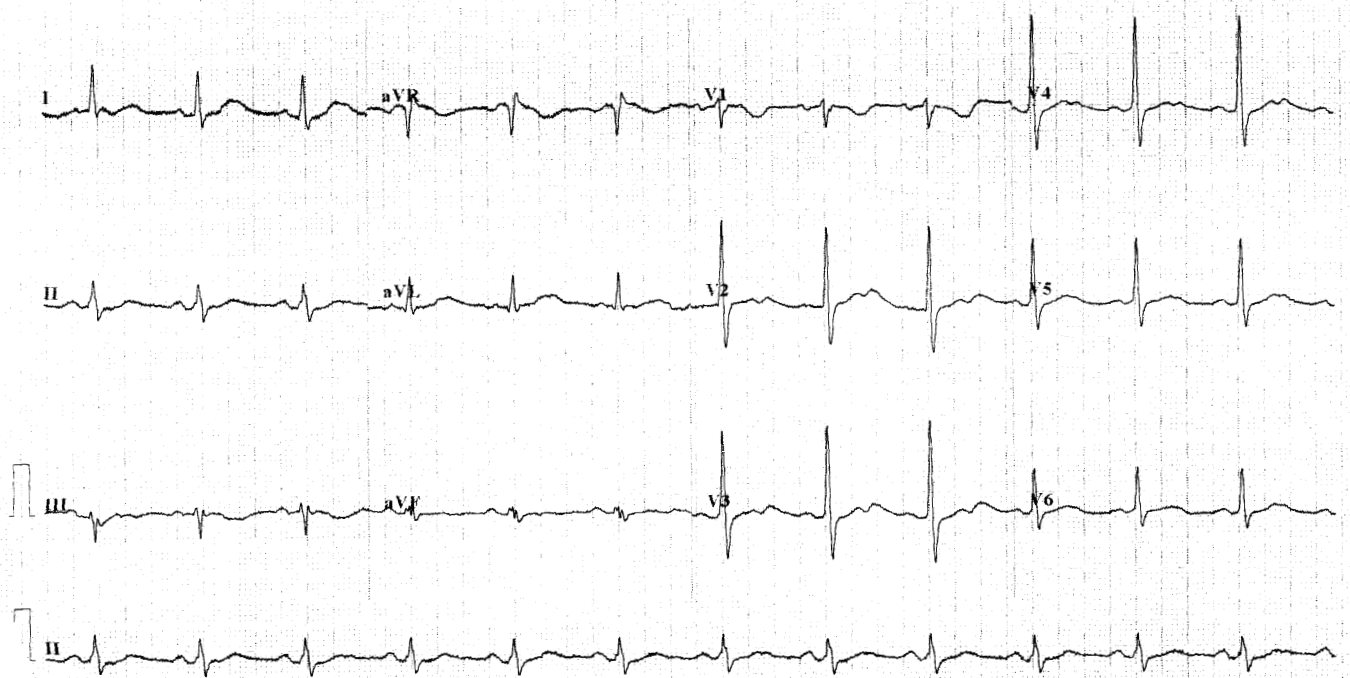
Unconfirmed diagnosis.



12011

HR	: 74	BPM	Diagnosis Information:
P Dur	: 133	ms	800: Sinus Rhythm
PR int	: 181	ms	141: QT Interval Prolongation
QRS Dur	: 120	ms	
QT/QTC int	: 440/489	ms	
P/QRS/T axis	: 46/5/3	°	
RV5/SV1 amp	: 1.284/0.420	mV	
RV5+SV1 amp	: 1.704	mV	
RV6/SV2 amp	: 0.876/0.837	mV	

Unconfirmed Report.



0.67~25Hz AC50 25mm/s 10mm/mV 4*2.5s+1r SE-1200Express V1.824 SEMIP V1.7

ID:
Name:

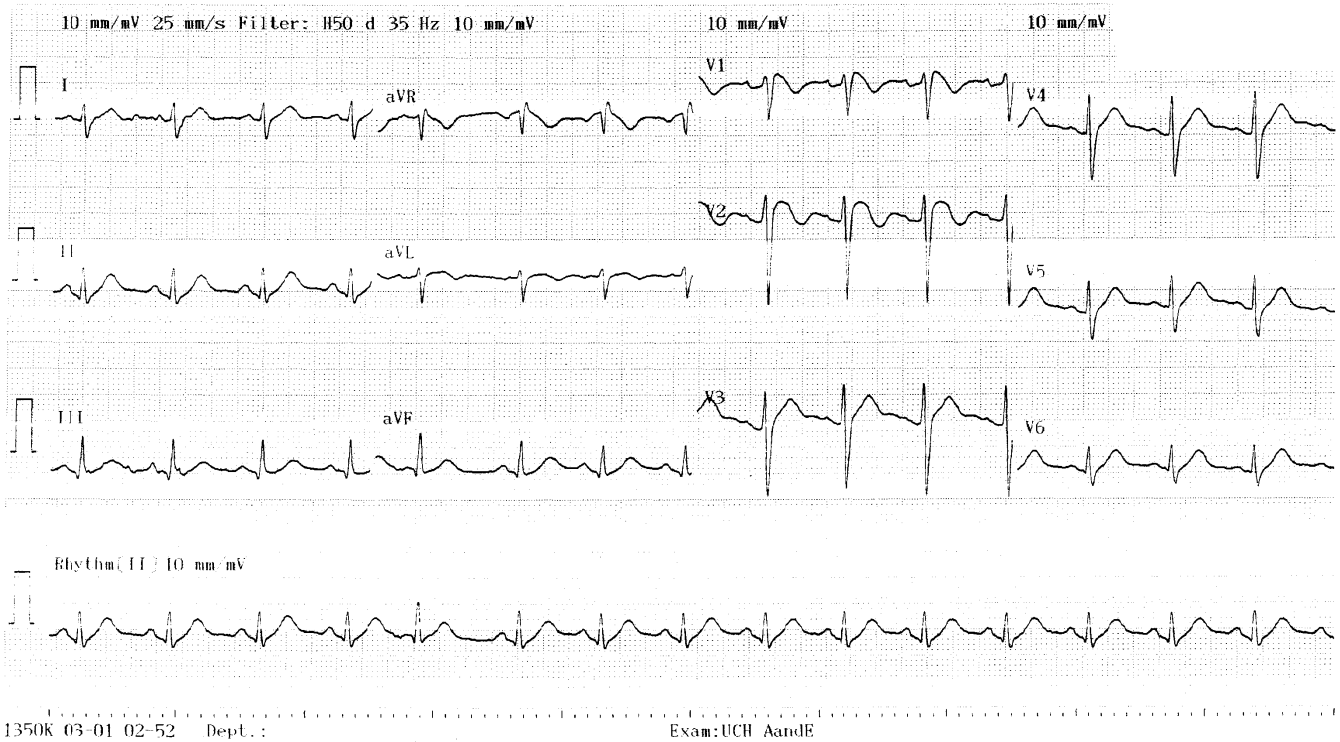
Apr-17-2010 3:12 PM

Sex: Birth Date: Years
cm kg mmHg
Medication:
Symptoms:
History:

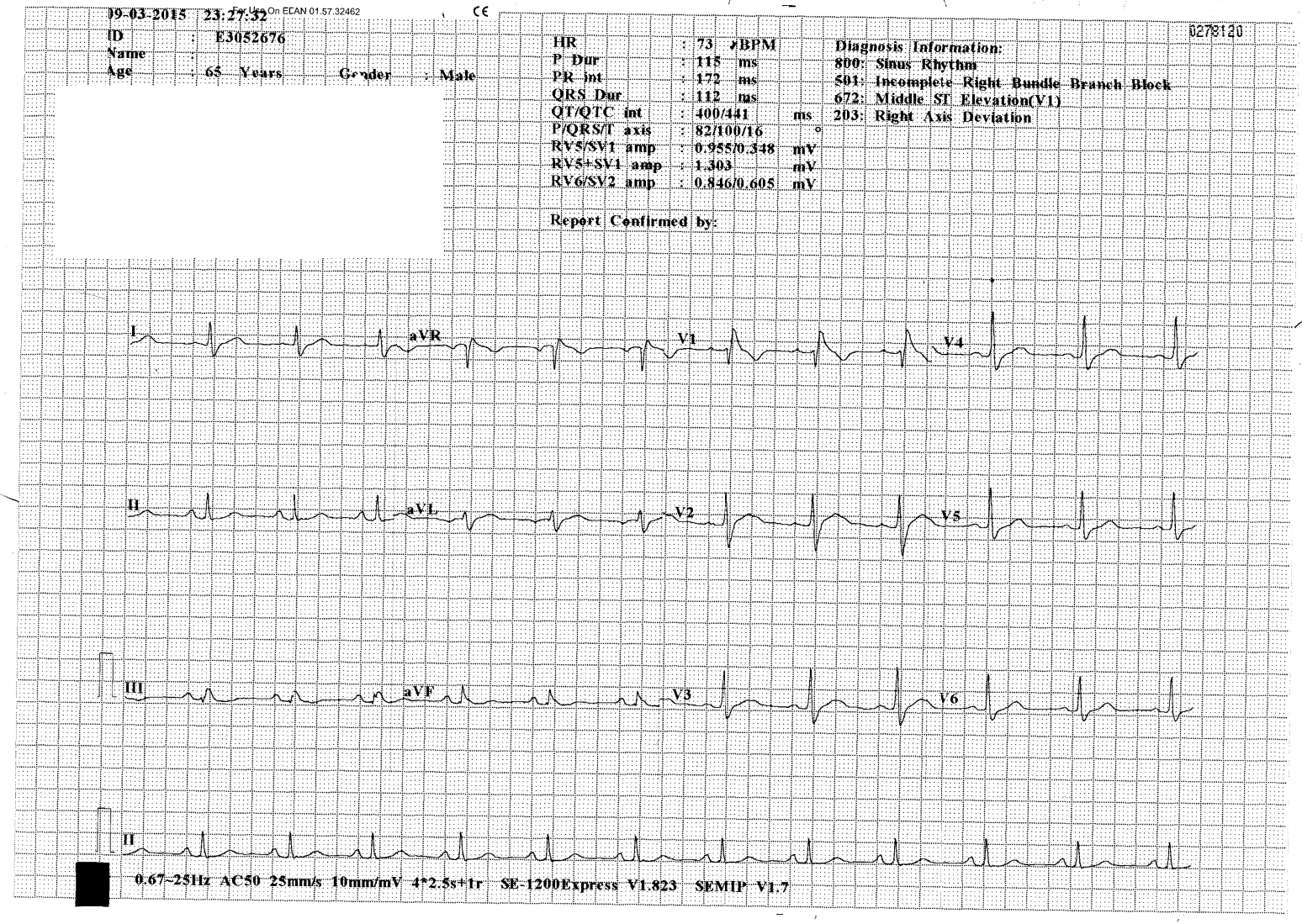
Vent rate	91	bpm
PR int	132	ms
QRS dur	112	ms
QT QTc int	382/ 431	ms
P/QRS/T axis	60/ 93/ 51	°
RV5/SV1 amp	0.730/ 0.760	mV
RV5+SV1 amp	1.490	mV

1100 Sinus rhythm
1470 with occasional supraventricular premature complexes
2320 Nonspecific intraventricular conduction delay
4436 Possible septal injury or acute infarct
7102 Moderate right axis deviation
9150 ** abnormal ECG **

Unconfirmed Report
Reviewed by:



1350K 03-01 02-52 Dept.: Exam:UCH AandE


09-03-2015 23:27:32
For Use On ECAN 01.57.32462
ID : E3052676
Name :
Age : 65 Years Gender : Male
HR : 73 /BPM
P Dur : 115 ms
PR int : 172 ms
QRS Dur : 112 ms
QT/QTC int : 400/441 ms
P/QRS/T axis : 82/100/16 °
RV5/SV1 amp : 0.955/0.348 mV
RV5+SV1 amp : 1.303 mV
RV6/SV2 amp : 0.846/0.605 mV
Report Confirmed by:
02781120
Diagnosis Information:
800: Sinus Rhythm
501: Incomplete Right Bundle Branch Block
672: Middle ST Elevation(V1)
203: Right Axis Deviation
I
aVR
V1
V4
II
aVL
V2
V5
III
aVF
V3
V6
II
0.67~25Hz AC50 25mm/s 10mm/mV 4*2.5s+1r SE-1200Express V1.823 SEMIP V1.7

64006

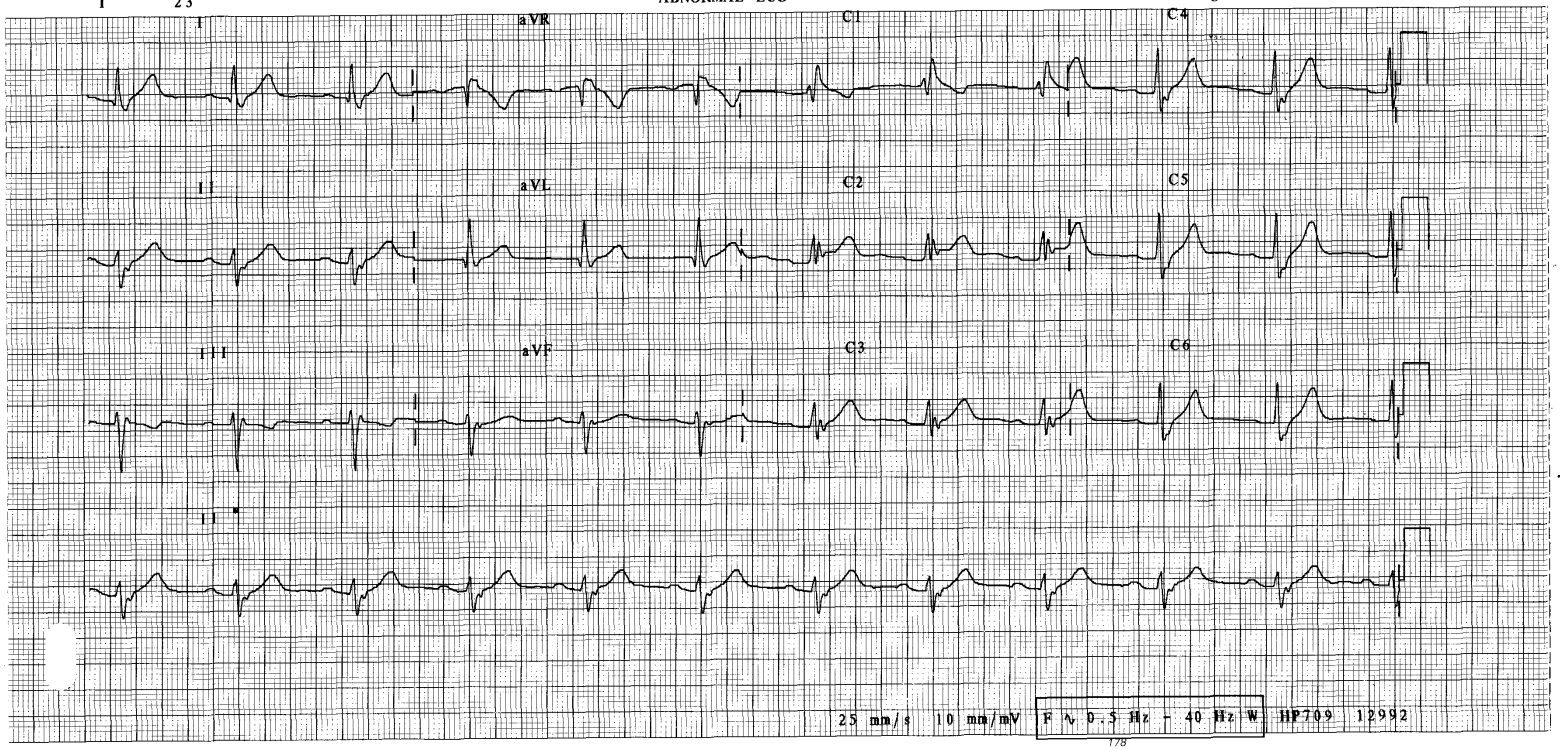
22-Nov-2010 08:40:05

Rate	67	. AGE NOT ENTERED, ASSUMED TO BE 50 YEARS FOR PURPOSE OF ECG INTERPRETATION
PR	221	. SINUS RHYTHM, RATE 67.....normal P axis, rate
QRSD	130	. FIRST DEGREE AV BLOCK.....PR>210 age 16-60 rate 51- 90
QT	404	. RBBB AND LAFB.....RBBB, QRS axis(-40,240)
QTc	426	

--Axis--	
P	50
QRS	-57
T	23

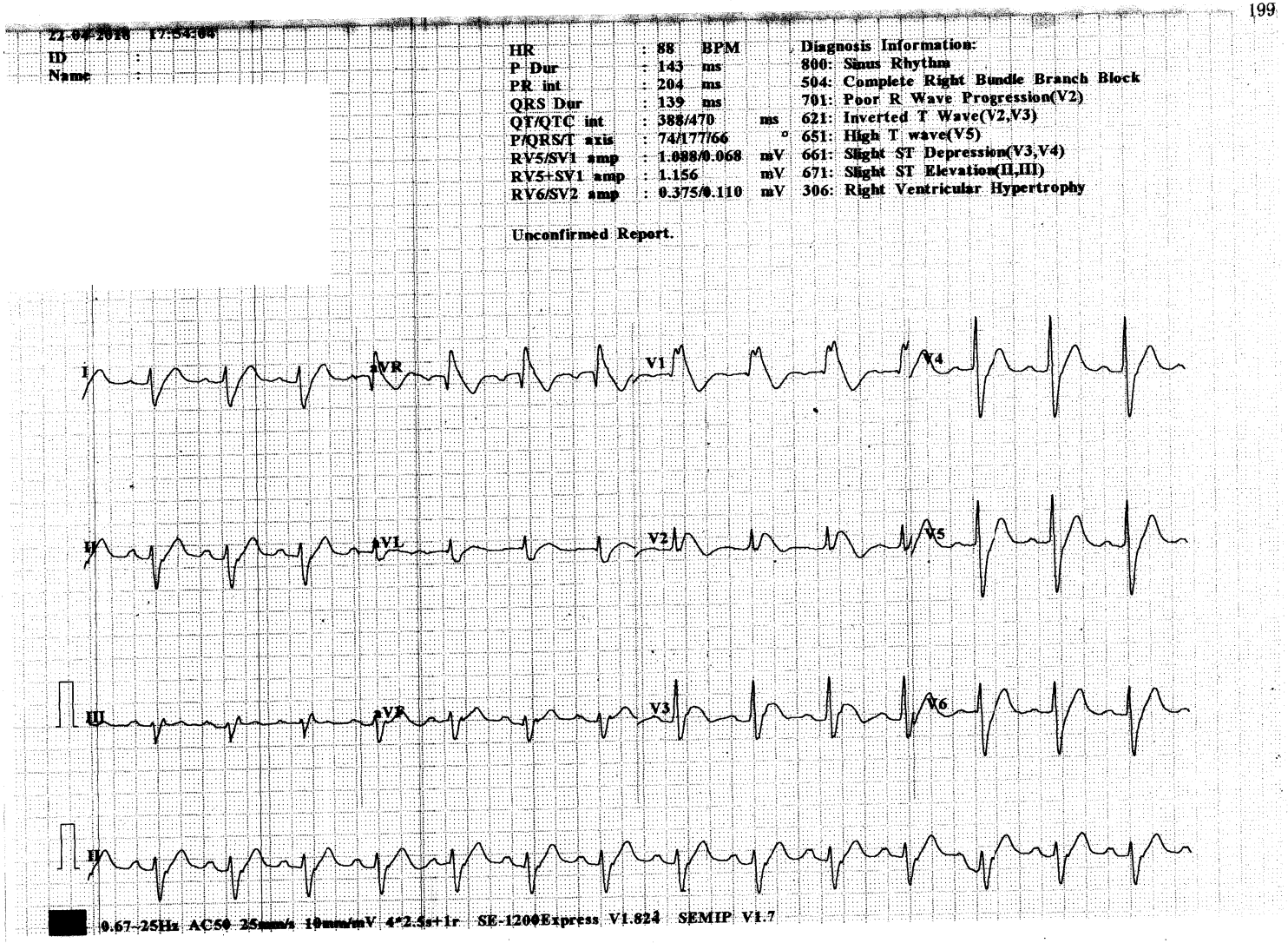
- ABNORMAL ECG -

Unconfirmed diagnosis.



178

26222


21-04-2018 17:54:08
ID :
Name :
HR : 88 BPM
P Dur : 143 ms
PR int : 204 ms
QRS Dur : 139 ms
QT/QTC int : 388/470 ms
P/QRS/T axis : 74/177/66 °
RV5/SV1 amp : 1.088/0.068 mV
RV5+SV1 amp : 1.156 mV
RV6/SV2 amp : 0.375/0.110 mV
Diagnosis Information:
800: Sinus Rhythm
504: Complete Right Bundle Branch Block
701: Poor R Wave Progression(V2)
621: Inverted T Wave(V2,V3)
651: High T wave(V5)
661: Slight ST Depression(V3,V4)
671: Slight ST Elevation(II,III)
306: Right Ventricular Hypertrophy
Unconfirmed Report.
I
aVR
V1
V4
II
aVL
V2
V5
III
aVF
V3
V6
II
0.67-25Hz AC50 25mm/s 10mm/mV 4*2.5s+1r SE-1200Express V1.824 SEMIP V1.7

61872

ID:
Name:

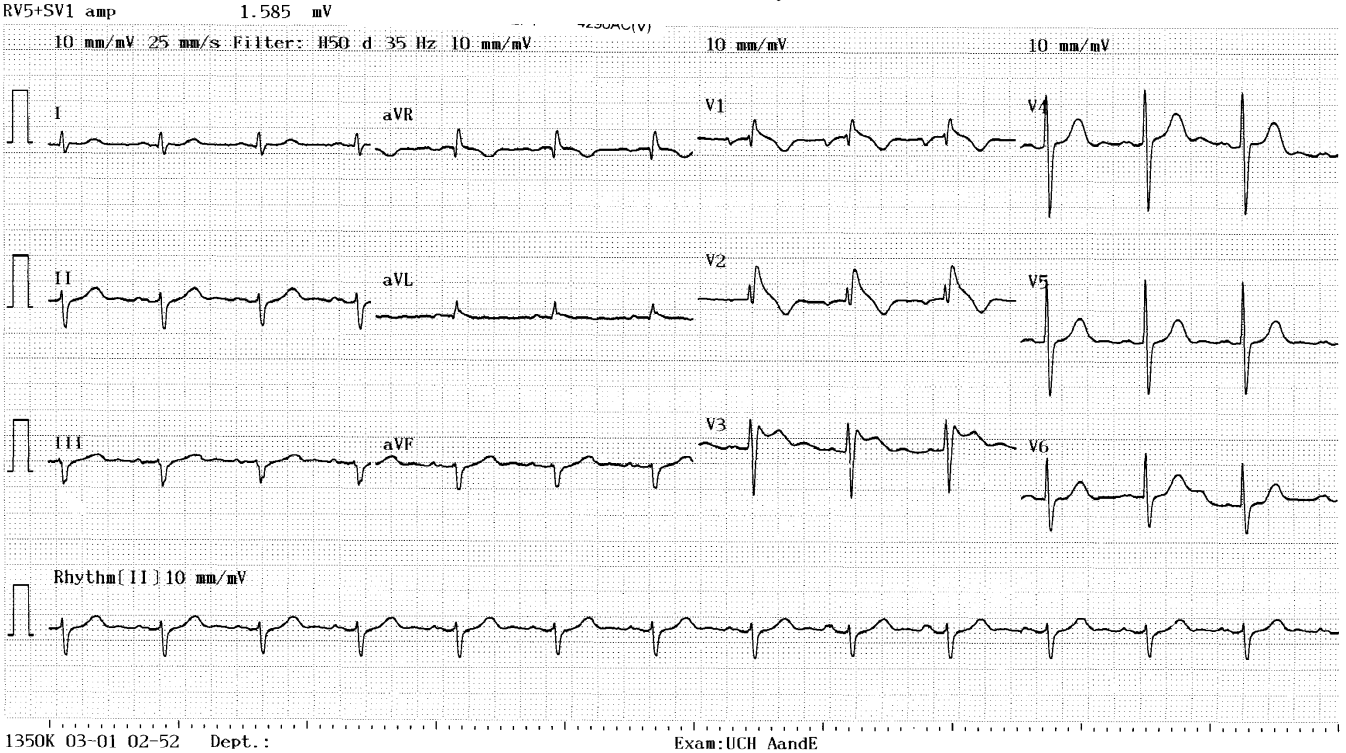
Jan-30-2012 9:49 PM

Sex: Birth Date: Years
cm kg mmHg
Medication:
Symptoms:
History:

Vent rate	78	bpm
PR int	182	ms
QRS dur	116	ms
QT/QTc int	392/ 426	ms
P/QRS/T axis	43/ -78/ 65	°
RV5/SV1 amp	1.380/ 0.205	mV
RV5+SV1 amp	1.585	mV

1100 Sinus rhythm
2440 Incomplete right bundle branch block
2630 Left anterior fascicular block
4136 Possible anterior injury or acute infarct
9150 ** abnormal ECG **

Unconfirmed Report
Reviewed by:



1350K 03-01 02-52 Dept.:

Exam:UCH AandE

61872

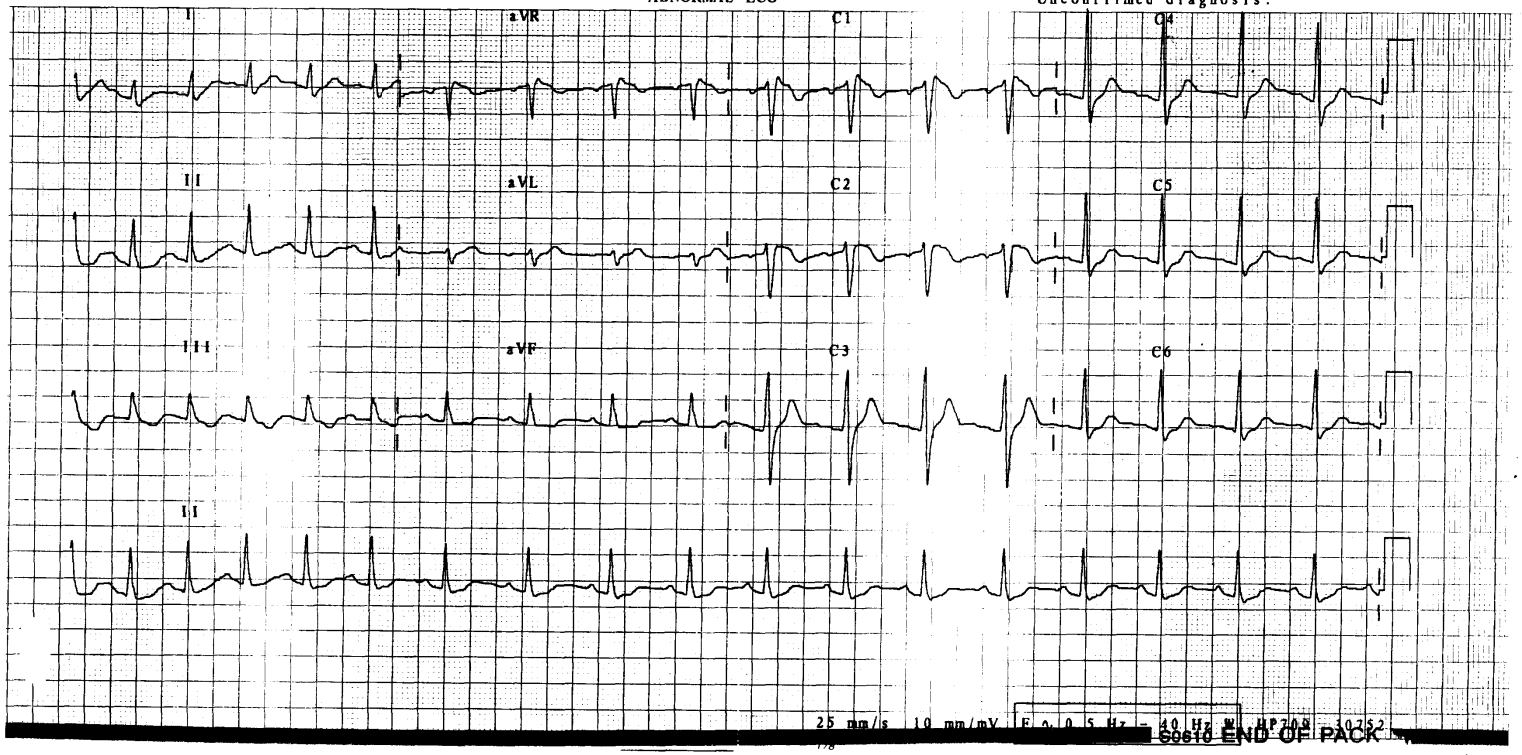
09-Apr-2011 22:31:00

Rate	108	. AGE NOT ENTERED, ASSUMED TO BE 50 YEARS FOR PURPOSE OF ECG INTERPRETATION
PR	178	. SINUS ARRHYTHMIA, VARIED RATE 93-143.....varied V-rate, mean>=100
QRSD	101	. BORDERLINE LEFT ATRIAL ABNORMALITY.....P>30mS, <-.10mV V1
QT	306	. INCOMPLETE RIGHT BUNDLE BRANCH BLOCK.....QRS>100, terminal axis(90,270)
QTc	410	

--Axis--	
P	70
QRS	69
T	-29

- ABNORMAL ECG -

Unconfirmed diagnosis.



S0810 END OF PACK

26222

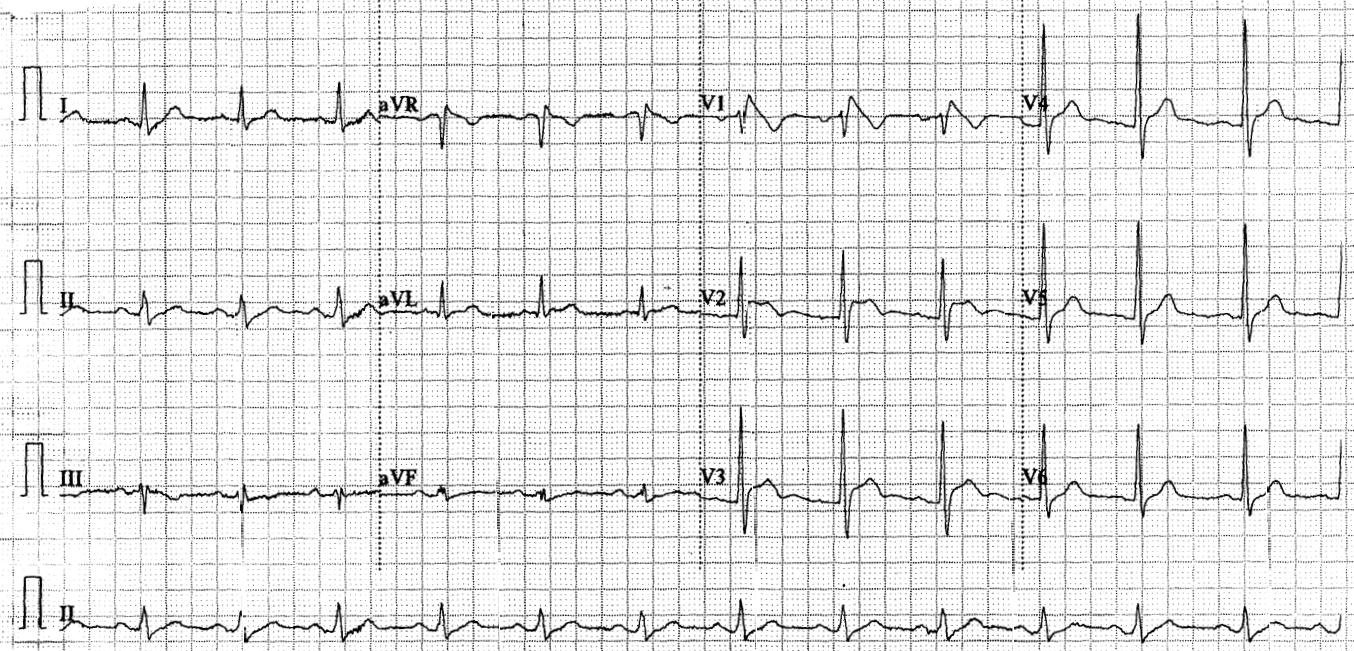
ID:

Years

HR	: 76	bpm
P	: 130	ms
PR	: 194	ms
QRS	: 111	ms
QT/QTc	: 368/416	ms
P/QRS/T	: 64/19/25	°
RV5/SV1	: 1.728/0.312	mV

Diagnosis Information:
Sinus Rhythm
Incomplete Right Bundle Branch Block
Slight ST Elevation(V2,V3,V4)

Unconfirmed Report.



0.67~25Hz AC50 25mm/s 10mm/mV 4*2.5s+1r ♥76 SE-1200Express V2.01 SEMIP V1.7

ID: [redacted] 03.10.2013 19:26:47

D.O.B.:
Meds:
Class:
Dr:
Tech:

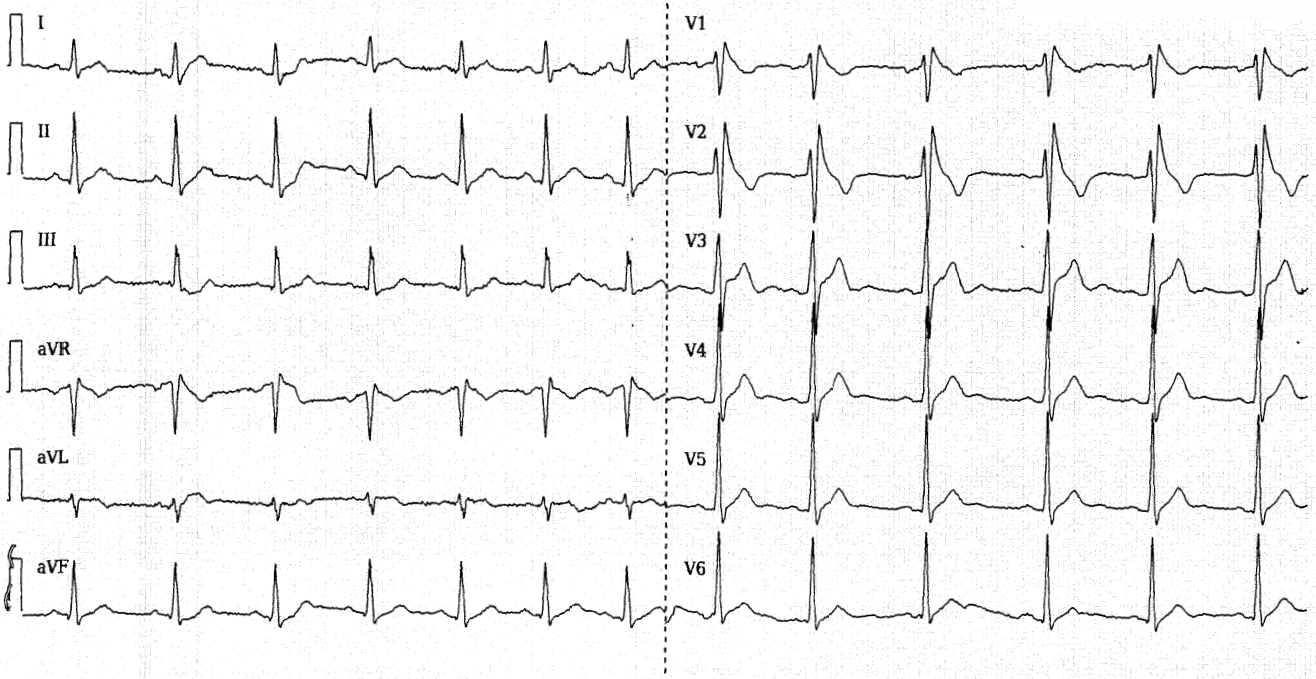
Vent. Rate:	78 bpm
RR Interval:	768 ms
PR Interval:	138 ms
QRS Duration:	142 ms
QT Interval:	370 ms
QTc Interval:	401 ms
QT Dispersion:	24 ms
P Axis:	52 deg
QRS Axis:	64 deg
T Axis:	60 deg

Comment:

-- Warning: Data quality may affect interpretation --
*** CONSIDER ACUTE STEMI ***
Sinus arrhythmia.
Right bundle branch block
Anteroseptal ST elevation, CONSIDER ACUTE INFARCT

Abnormal ECG

* Unconfirmed Analysis *



L: 10 mm/mV
C: 10 mm/mV

QTc: Hodges

KWH A&E1

Serial #:E8500-002335

25 mm/s
~STABLE 40 Hz

25005

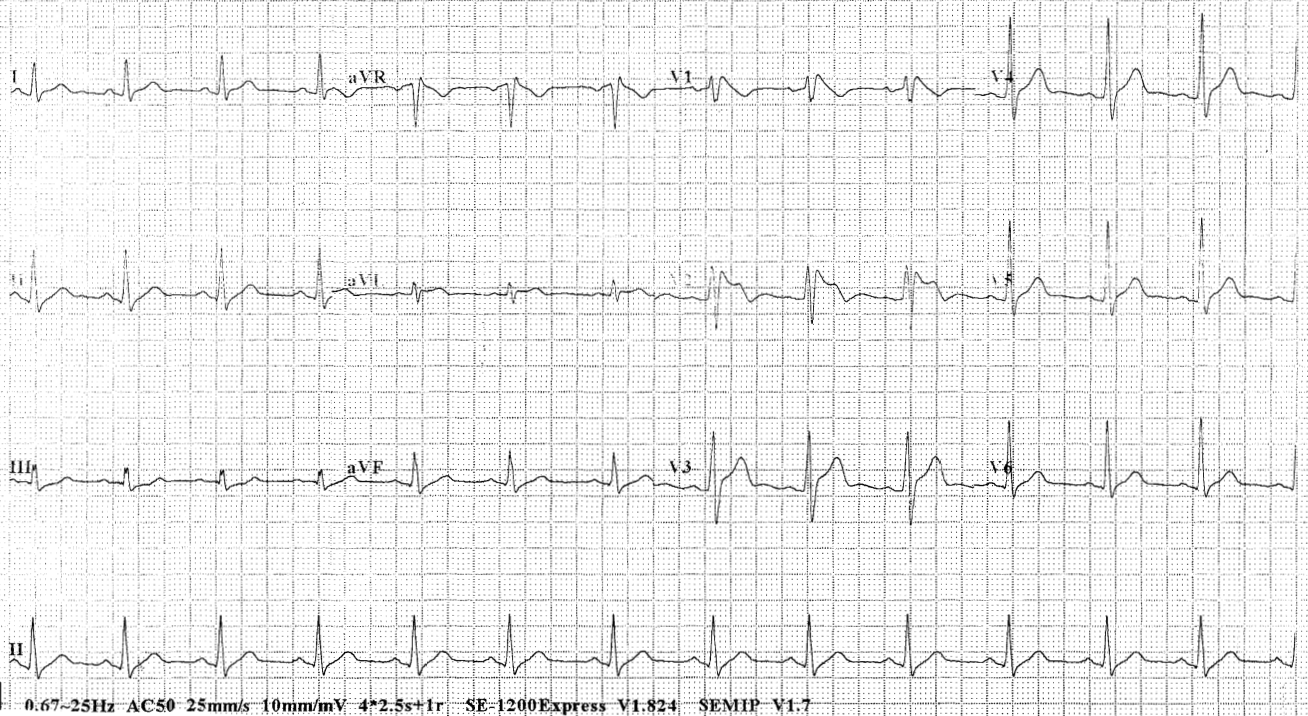
08-05-2016 10:51:35

ID
Name
Age

HR	: 79	BPM	
P Dur	: 109	ms	
PR int	: 163	ms	
QRS Dur	: 111	ms	
QT/QTC int	: 357/410	ms	
P/QRS/T axis	: 52/39/38	°	
RV5/SV1 amp	: 1.539/0.246	mV	
RV5+SV1 amp	: 1.785	mV	
RV6/SV2 amp	: 1.281/0.547	mV	

Diagnosis Information:
800: Sinus Rhythm
501: Incomplete Right Bundle Branch Block
671: Slight ST Elevation(V4)

Unconfirmed Report.



0.67~25Hz AC50 25mm/s 10mm/mV 4*2.5s+1r SE-1200Express V1.824 SEMIP V1.7

23006

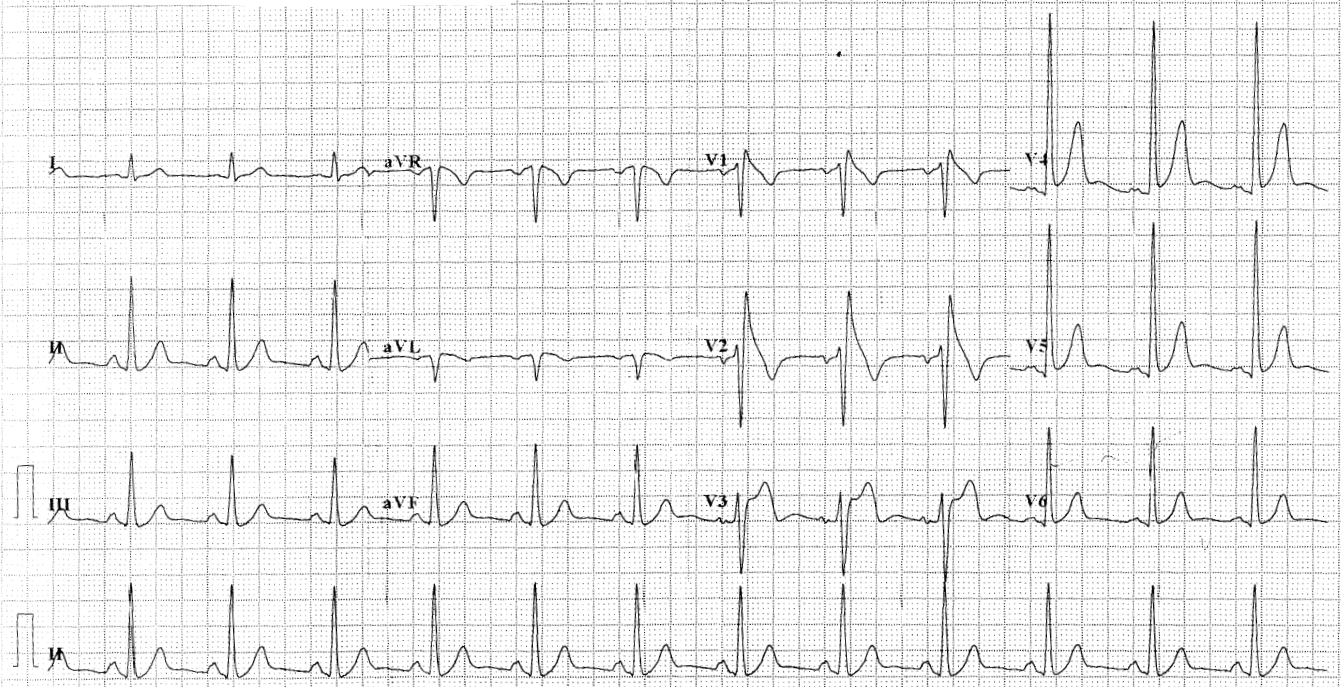
0049109

Name :
Age : 56 Years Gender : Male

HR	: 75	BPM	
P Dur	: 107	ms	
PR int	: 144	ms	
QRS Dur	: 105	ms	
QT/QTC int	: 367/410	ms	
P/QRS/T axis	: 77/78/70	°	
RV5/SV1 amp	: 2.812/0.931	mV	
RV5+SV1 amp	: 3.743	mV	
RV6/SV2 amp	: 1.836/1.317	mV	

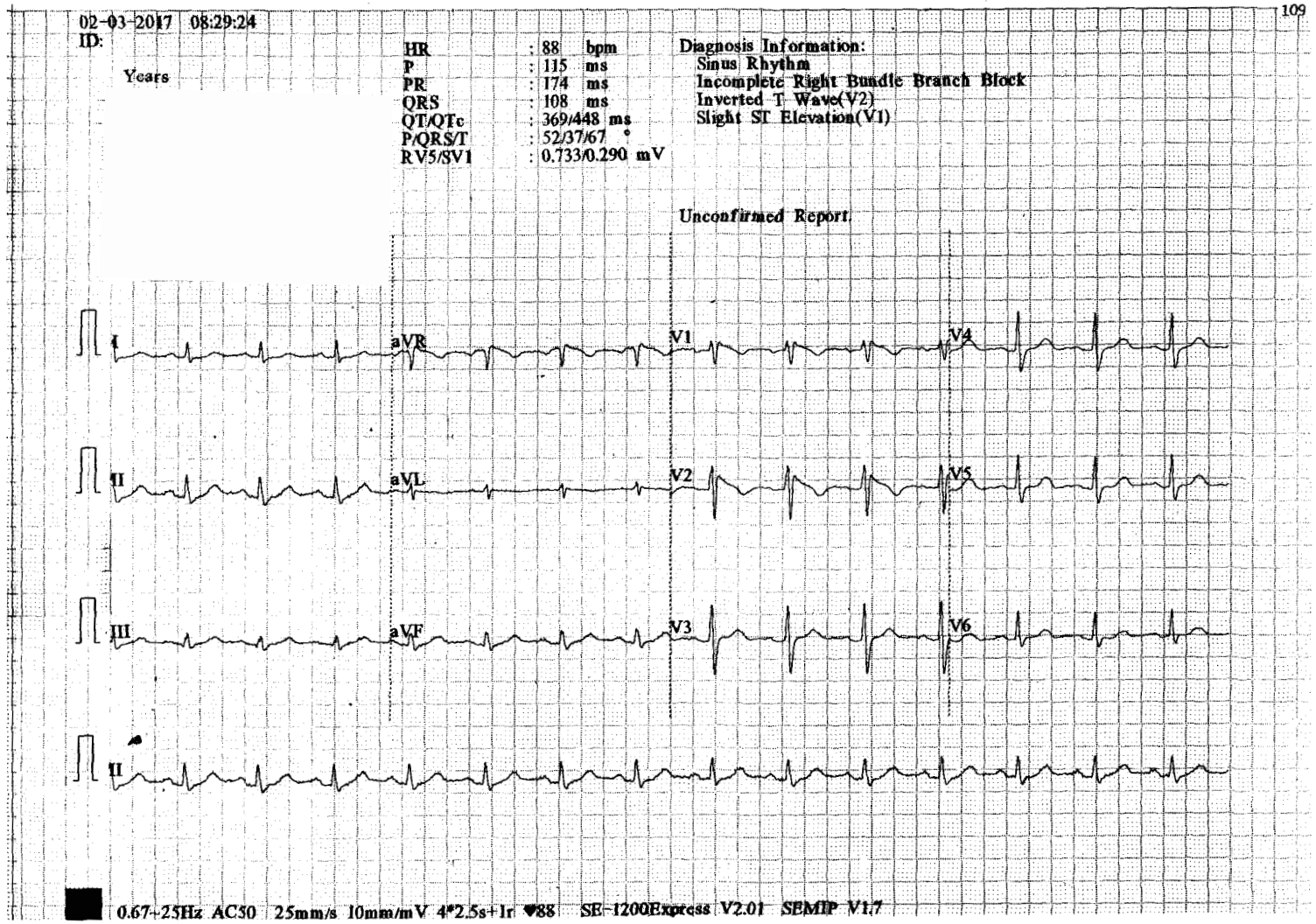
Diagnosis Information:
800: Sinus Rhythm
621: Inverted T Wave(V2)
671: Slight ST Elevation(V4)
301: High Voltage(Left Ventricle)

Unconfirmed Report.



0.67~25Hz AC50 25mm/s 10mm/mV 4*2.5s+1r SE-1200Express V1.824 SEMIP V1.7

64006


02-03-2017 08:29:24
ID:
Years
HR : 88 bpm
P : 115 ms
PR : 174 ms
QRS : 108 ms
QT/QTc : 369/448 ms
P/QRS/T : 52/37/67 °
RV5/SV1 : 0.733/0.290 mV
Diagnosis Information:
Sinus Rhythm
Incomplete Right Bundle Branch Block
Inverted T Wave(V2)
Slight ST Elevation(V1)
Unconfirmed Report
I
aVR
V1
V4
II
aVL
V2
V5
III
aVF
V3
V6
II
0.67-25Hz AC50 25mm/s 10mm/mV 4*2.5s+1r ♥88 SE-1200Express V2.01 SEMP V1.7

15-03-2013 15:44:26

084075

ID :
Name :
Age : Years

HR	: 61	BPM	
P Dur	: 117	ms	
PR int	: 228	ms	
QRS Dur	: 136	ms	
QT/QTC int	: 469/475	ms	
P/QRS/T axis	: 58/122/30	°	
RV5/SV1 amp	: 1.216/0.085	mV	
RV5+SV1 amp	: 1.301	mV	
RV6/SV2 amp	: 0.921/0.000	mV	

Diagnosis Information:
800: Sinus Rhythm
410: First-degree Atrioventricular Block
504: Complete Right Bundle Branch Block
522: Suspect Bifascicular Bundle Block
204: Marked Right Axis Deviation

Report Confirmed by:

I aVR V1 V4

II aVL V2 V5

III aVF V3 V6

II

0.67~45Hz AC50 25mm/s 10mm/mV 4*2.5s+1r SE-12Express V1.82 SEMIP V1.5

12011

12-Aug-2011 08:12:49

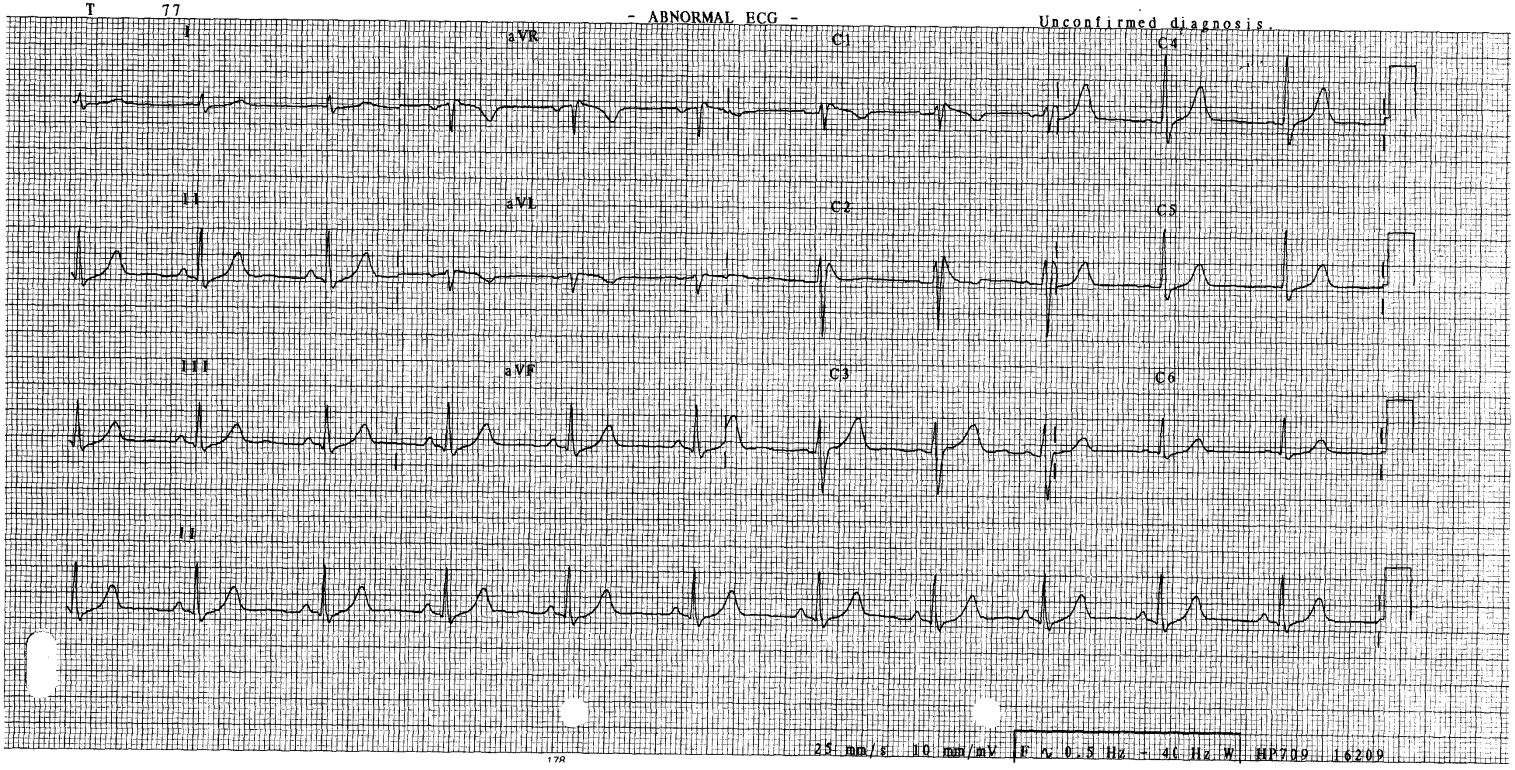
(2)

Rate	64	. AGE NOT ENTERED, ASSUMED TO BE 50 YEARS FOR PURPOSE OF ECG INTERPRETATION
PR	154	. NORMAL SINUS RHYTHM, RATE 64.....normal P axis, PR, rate & rhythm
QRSD	110	. INCOMPLETE RIGHT BUNDLE BRANCH BLOCK.....QRS>100, terminal axis(90,270)
QT	406	
QTc	419	

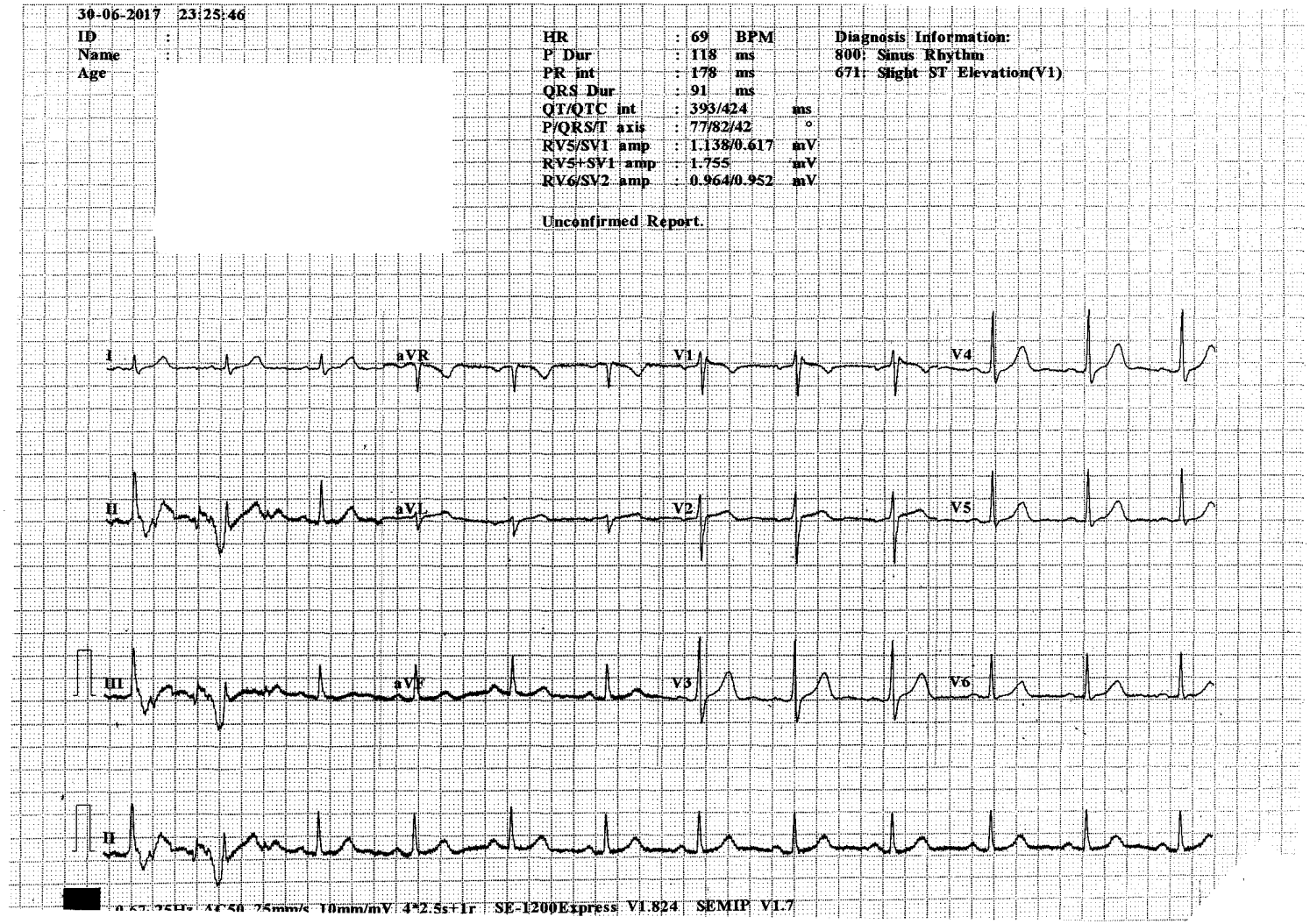
--Axis--

P	81
QRS	87
T	77

- ABNORMAL ECG - Unconfirmed diagnosis.



26222


30-06-2017 23:25:46
ID :
Name :
Age
HR : 69 BPM
P Dur : 118 ms
PR int : 178 ms
QRS Dur : 91 ms
QT/QTC int : 393/424 ms
P/QRS/T axis : 77/82/42 °
RV5/SV1 amp : 1.138/0.617 mV
RV5+SV1 amp : 1.755 mV
RV6/SV2 amp : 0.964/0.952 mV
Unconfirmed Report.
Diagnosis Information:
800: Sinus Rhythm
671: Slight ST Elevation(V1)
I
aVR
V1
V4
II
aVL
V2
V5
III
aVF
V3
V6
II
SE-1200Express V1.824 SEMIP V1.7

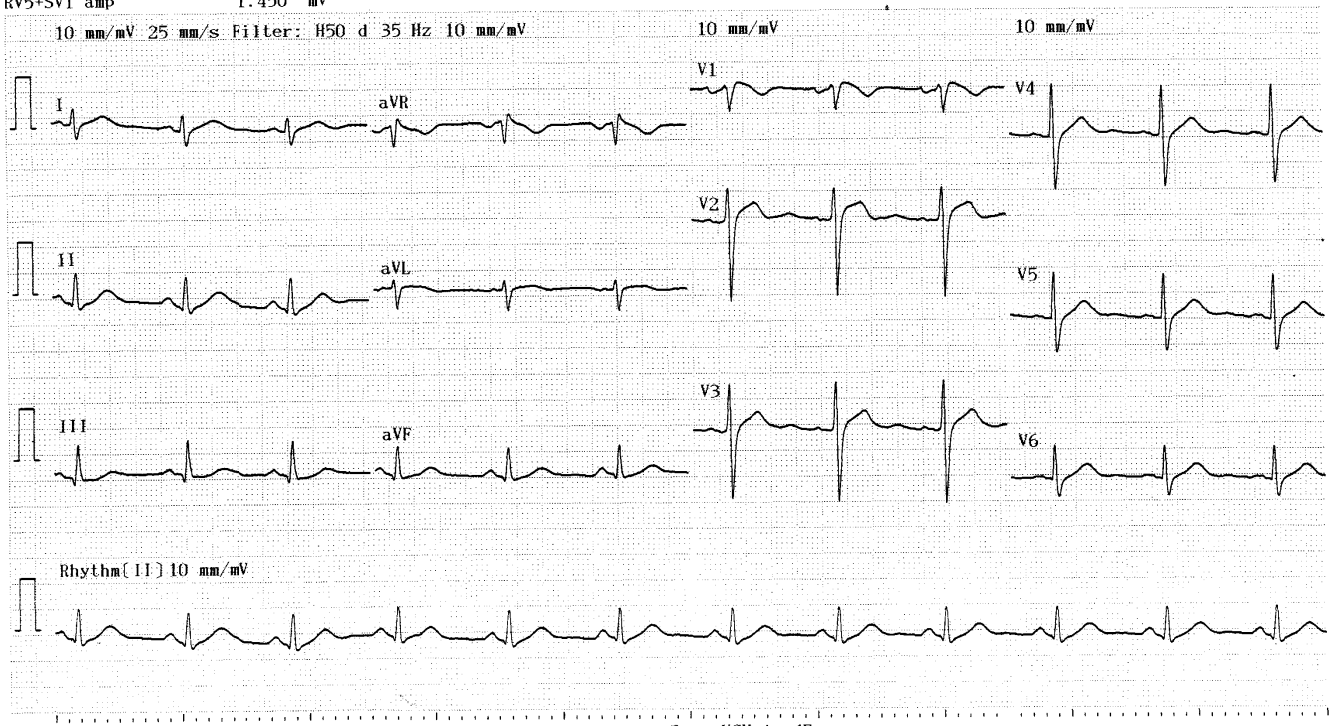
ID:
Name:
Sex: Birth Date: Years
cm kg mmHg
Medication:
Symptoms:
History:

Jul-20-2015 7:19 AM

1100 Sinus rhythm
9110 ** normal ECG **

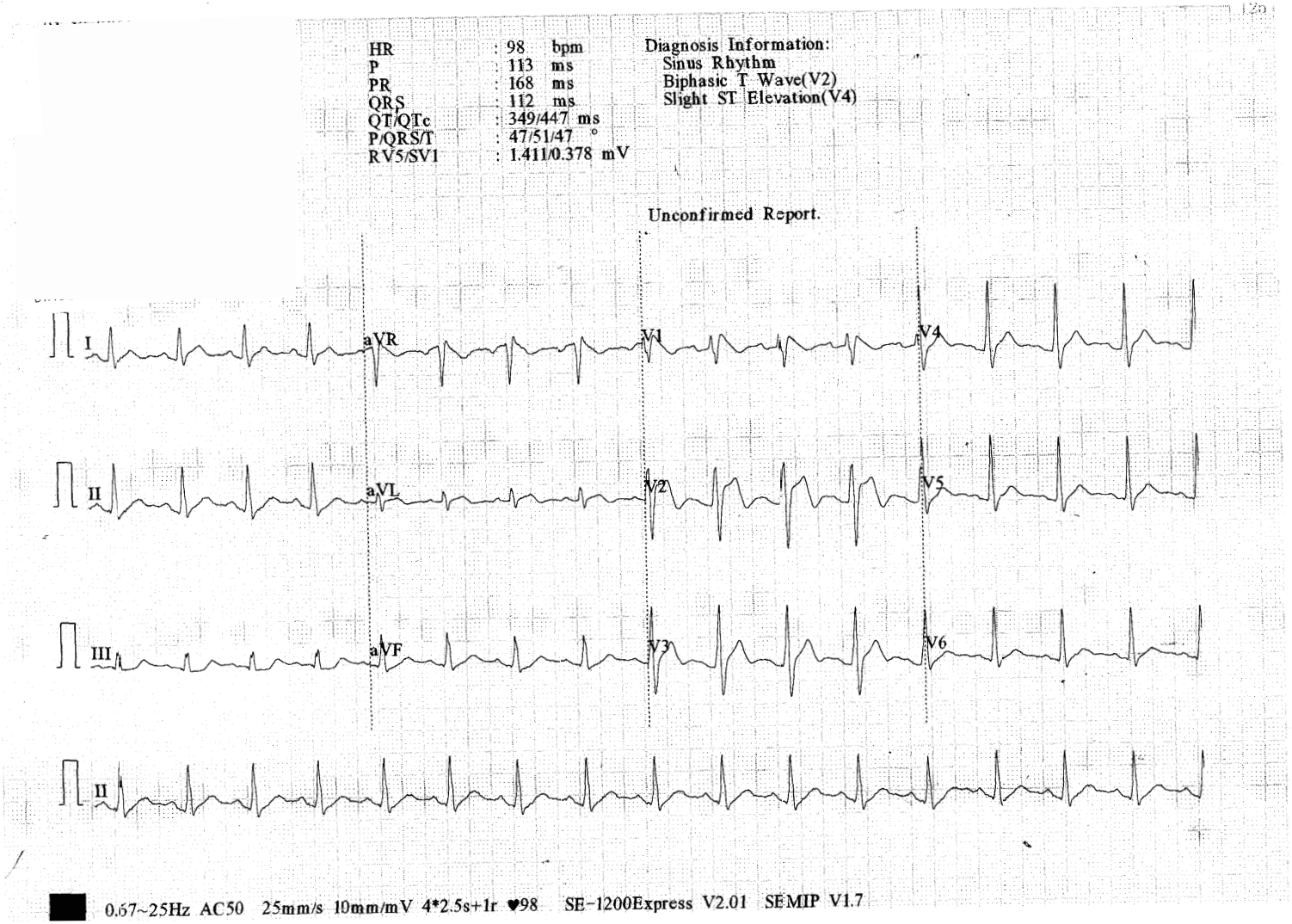
Vent rate	70	bpm
PR int	154	ms
QRS dur	106	ms
QT/QTc int	388/ 408	ms
P/QRS/T axis	63/ 88/ 46	°
RV5/SV1 amp	0.935/ 0.515	mV
RV5+SV1 amp	1.450	mV

Unconfirmed Report
Reviewed by:



1350K 03-01 02-52 Dept.:

Exam:UCH AandE

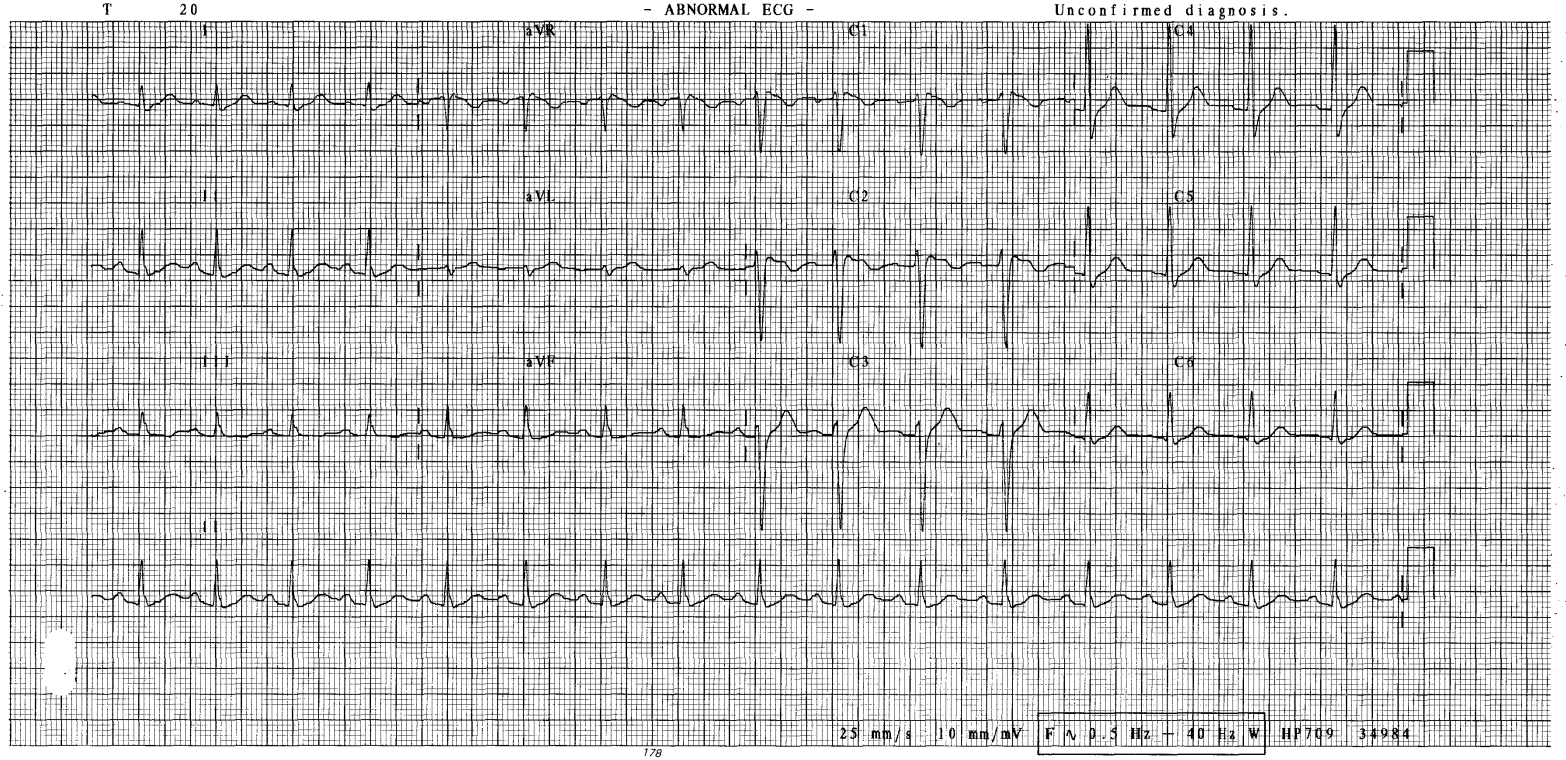

HR : 98 bpm
P : 113 ms
PR : 168 ms
QRS : 112 ms
QT/QTc : 349/447 ms
P/QRS/T : 47/51/47 °
RV5/SV1 : 1.411/0.378 mV
Diagnosis Information:
Sinus Rhythm
Biphasic T Wave(V2)
Slight ST Elevation(V4)
Unconfirmed Report.
I
aVR
V1
V4
II
aVL
V2
V5
III
aVF
V3
V6
II
0.67~25Hz AC50 25mm/s 10mm/mV 4*2.5s+1r ♥98 SE-1200Express V2.01 SEMIP V1.7

30-Mar-2013 15:19:51

Rate	97	. AGE NOT ENTERED, ASSUMED TO BE 50 YEARS FOR PURPOSE OF ECG INTERPRETATION
PR	188	. NORMAL SINUS RHYTHM, RATE 97.....normal P axis, PR, rate & rhythm
QRSD	107	. BORDERLINE LEFT ATRIAL ABNORMALITY.....P>30mS, <-.10mV V1
QT	341	. INCOMPLETE RIGHT BUNDLE BRANCH BLOCK.....QRS>100, terminal axis(90,270)
QTc	433	

--Axis--	
P	62
QRS	69
T	20

- ABNORMAL ECG - Unconfirmed diagnosis.



178

26222