## Positive, negative and IgG - controls for Immunohistochemistry (IHC)



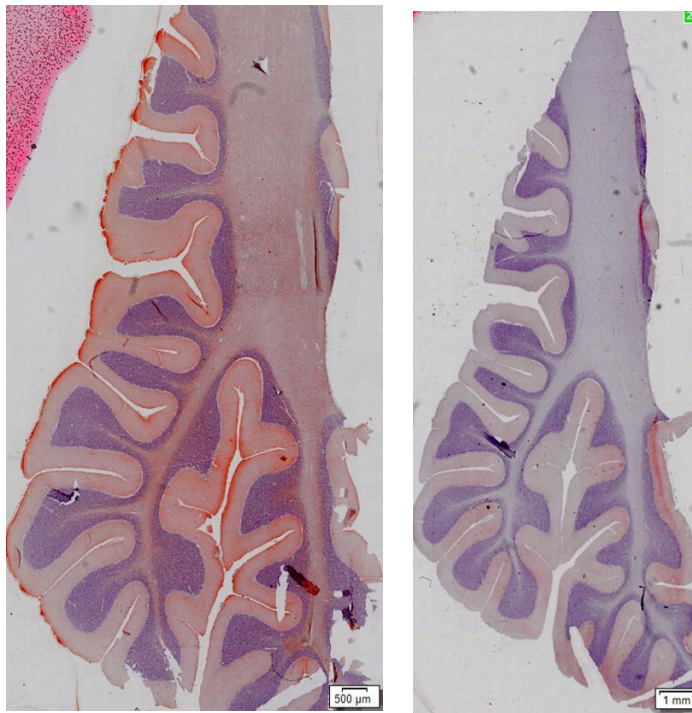

**A**

**B**

Supplementary Figure 1. Histological images of the positive controls (human cerebellum, **A**: CD90 and **B**: CD117)



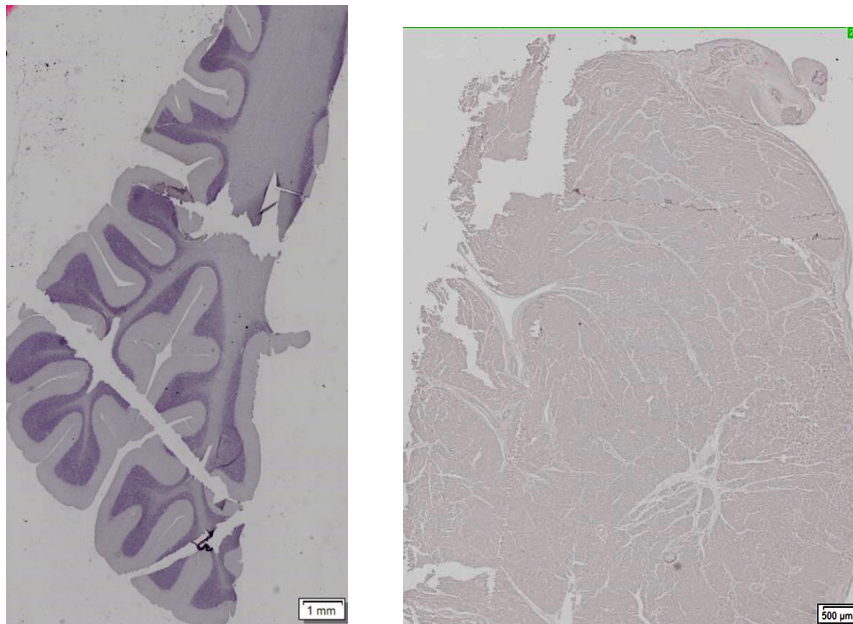

**C**

**D**

Supplementary Figure 2. Histological images of the IgG – control (**C**: human cerebellum, **D**: human myocardium)



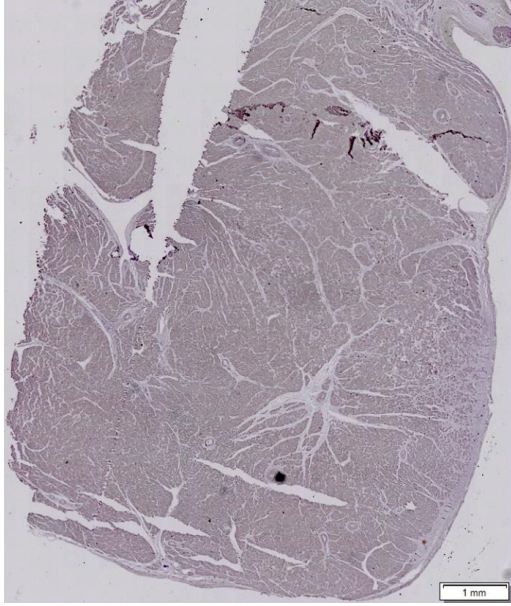

**E**  
Supplementary Figure 3. Histological image of the negative control (**E**: human myocardium)